# Ultrasound-guided thrombin injection as a preferable method of treatment for iatrogenic pseudoaneurysms after invasive cardiovascular procedures – a single-center experience

### Jacek Kurzawski<sup>1</sup>, Łukasz Piątek<sup>2</sup>, Łukasz Zandecki<sup>2</sup>, Karolina Piątek<sup>2</sup>, Łukasz Turek<sup>2</sup>

<sup>1</sup>2<sup>nd</sup> Department of Cardiology, Świętokrzyskie Cardiology Centre, Kielce, Poland <sup>2</sup>Collegium Medicum, Jan Kochanowski University, Kielce, Poland

> Adv Interv Cardiol 2021; 17, 4 (66): 376–380 DOI: https://doi.org/10.5114/aic.2021.111039

#### Abstract

**Introduction:** Arterial cannulation is inherently associated with a risk of vascular complications including pseudoaneurysm (psA) that are encountered in both radial and femoral artery access. Among various methods of treatment of pseudoaneurysm the most popular are: watchful waiting for a spontaneous resolution, ultrasound-guided compression, ultrasound-guided thrombin injection (UGTI) and surgical treatment. In many previous reports nonsurgical methods appeared to be effective in most cases.

Aim: To evaluate the incidence, characteristics as well as treatment scheme of iatrogenic pseudoaneurysms in a single high-volume cardiovascular intervention center.

**Material and methods:** The study is a prospective analysis of femoral artery and radial artery pseudoaneurysm cases in a 6-year period (2015–2020) in Świętokrzyskie Cardiology Centre in Kielce, Poland. Analysis of baseline characteristics, treatment and outcomes of all pseudoaneurysm cases was performed.

**Results:** Among a total number of 7268 cardiovascular procedures, with 49.2% being of the radial approach, we diagnosed 113 cases of psA. Global prevalence of femoral artery pseudoaneurysm was 1.29% and that of radial artery pseudoaneurysm was 0.30%. Only 2 patients with femoral puncture were primarily qualified for surgical treatment due to large size of the pseudoaneurysm. The vast majority of patients underwent successful nonsurgical therapy with the major predominance of the UGTI procedure. Effectiveness of the first thrombin injection was as high as 90% in RPA and 85% in FPA, whereas all of the consecutive attempts were successful.

**Conclusions:** UGTI is nowadays a very effective and safe method of iatrogenic pseudoaneurysm treatment that prevents further necessary surgical procedures.

Key words: radial approach, access site, femoral approach.

#### Summary

Ultrasound-guided thrombin injection (UGTI) is nowadays a very effective and safe method of iatrogenic pseudoaneurysm treatment. In the period 2015–2020 in our center we observed a total of 113 cases of iatrogenic pseudoaneurysms associated with the previous cardiovascular invasive procedures. Two different localizations of psA were encountered: femoral artery (102) and radial artery (11 cases), respectively. The vast majority of that cohort (in total 106 individuals) was successfully treated with the UGTI procedure. In high-volume centers the risk of an unsuccessful measure is negligibly low. Indispensable for the positive procedure outcome are adjusted equipment and optimal injection technique.

## Introduction

The radial artery (RA) has nowadays emerged as the preferable access site for a majority of cardiovascular

procedures due the fact that it has been associated with lower incidence of local complications in comparison to the femoral artery (FA) approach [1, 2], even though

#### Corresponding author:

Łukasz Piątek PhD, Collegium Medicum, Jan Kochanowski University, Kielce, Poland, phone: +48 504 590 245, e-mail: piatas22@op.pl Received: 29.09.2021, accepted: 12.10.2021.

transfemoral access remains widely used especially when larger sheaths are required [3]. Evident examples of the above are: inability to apply transradial access for coronary artery catherization, intra-aortic balloon pump positioning as well as some types of electrophysiology procedures. Arterial cannulation is inherently associated with a risk of vascular complications including pseudoaneurysm (psA) that are encountered in both radial and femoral artery access cases [1-5]. Pseudoaneurysm is caused by a perforation in the arterial wall leading to blood flow into perivascular tissue, forming a sac that is surrounded by adventitia [3]. Among the various methods of treatment of psA the most popular are: watchful waiting for a spontaneous resolution, ultrasound-guided compression therapy (UGCT), ultrasound-guided thrombin injection (UGTI) as well as surgical treatment [1, 3]. Non-surgical methods remain effective in most cases, so they appear to be preferable methods for dealing with pseudoaneurysms.

# Aim

The aim of the study was to evaluate the incidence, characteristics and treatment scheme of iatrogenic psA in a single high-volume cardiovascular interventions center. We attempted to reveal the main disparities both in clinical characteristics and efficacy of non-surgical therapy of RA and FA pseudoaneurysms.

# Material and methods

The study is a prospective analysis of femoral artery and radial artery pseudoaneurysm cases in a 6-year period (2015–2020) in Świętokrzyskie Cardiology Centre in Kielce, Poland. Among a wide range of cardiovascular procedures coronary artery catheterizations predominated with a total number of 7268. Transfemoral access was applied in 3689 (50.8%) interventions whereas transradial access was applied in 3589 (49.2%). Additionally, 2974 electrophysiology procedures as well as 1187 neurosurgical (concerning intracranial arteries) interventions were performed. All the above were pursued via femoral artery puncture. In the whole cohort 113 cases of pseudoaneurysm were diagnosed altogether. A routine ultrasound assessment of the puncture site was performed in a vast majority of patients after the interventional procedure during the index hospitalization. Nevertheless, 10 (8.8%) cases of psA were confirmed in ultrasonography after the discharge. The preferred method of pseudoaneurysm treatment in our center UGTI, which was applied in 106 (95.5% of all psA) cases.

# Results

In the 2015–2020 period in our center we observed a total of 113 cases of iatrogenic pseudoaneurysms associated with the previous cardiovascular invasive procedures. Two different locations of psA were encountered: the femoral artery in 102 and the radial artery in 11 cases. The former related to: interventional treatment of coronary artery disease (81 cases of psA among 3789 invasive procedures: coronary angiography (CA) – 32, percutaneous coronary intervention (PCI) – 47 and intra-aortic balloon pump (IABP) placement – 2), electrophysiology procedures (15 cases of psA among 2974) and endovascular procedures in neurosurgery (6 cases of psA among 1187). The latter was solely encountered in coronary artery disease procedures (11 cases of psA among 3589; 4 cases after CA and 7 after PCI). Global

Table I. Baseline characteristics of radial artery and femoral artery pseudoaneurysm (psA) cohorts

Parameter	Radial artery psA n = 11	Femoral artery psA n = 102	<i>P</i> -value
Age	75.9 ±7.3	67.7 ±12.1	0.02
Female sex	8 (72.7%)	54 (52.9%)	0.35
BSA [m <sup>2</sup> ]	1.7 ±0.1	1.9 ±0.2	0.06
Comorbidities:			
Hypertension	10 (90.0%)	71 (69.6%)	0.26
Diabetes	6 (54.5%)	22 (21.6%)	0.04
Dyslipidemia	7 (63.6%)	64 (62.7%)	0.79
Heart failure	3 (27.3%)	39 (38.2%)	0.70
Intervention:			0.02
STEMI	1 (9.1%)	30 (29.4%)	
NSTE-ACS	6 (54.5%)	40 (39.2%)	
Scheduled CA or PCI	4 (36.4%)	8 (7.8%)	
Electrophysiology	0 (0%)	15 (14.7%)	
Other	0 (0%)	9 (8.8%)	
Sheath size 6 or less	11 (100%)	59 (57.8%)	0.02

BSA – body surface area, STEMI – ST-segment elevation myocardial infarction, NSTE-ACS – nonST-segment elevation acute coronary syndrome, CA – coronary angiography, PCI – percutaneous coronary intervention. prevalence of femoral artery pseudoaneurysm (FPA) was 1.29% (0.66% after CA, 2.22% after PCI and 3.77% after IABP) and radial artery pseudoaneurysm (RPA) was 0.30% (0.17% after CA and 0.56% after PCI).

The clinical characteristics of FPA and RPA cohorts are presented in Table I. Patients with radial artery psA were older and more often suffered from diabetes. There were differences in indications for invasive procedures between these two groups. In addition, the average sheath size was smaller in radial artery pseudoaneurysm cases (Table I).

When comparing medical treatment in both groups there were no important disparities (Table II). Clinical manifestations of psA were similar in FPA and RPA except for pulsation that was more common in radial artery psA (Table III). Conversely, volume of psA and psA neck length were higher in the FPA group (Table III).

Among RPA a vast majority of patients underwent UGTI whereas in 1 case a spontaneous embolization of psA occurred. In the FPA cohort 2 patients were primarily qualified for surgical treatment due to large size of the pseudoaneurysm. Remaining patients underwent successful nonsurgical therapy with predominance of the UGTI procedure (Table IV). Effectiveness of the first thrombin injection was 90% in RPA and 85% in FPA, whereas all of the consecutive attempts were successful (Figure 1). Total amount of injected thrombin is presented in Table IV.

Among individuals in whom a hemoglobin drop was observed after the procedure higher blood loss was en-

Parameter	Radial artery psA n = 11	Femoral artery psA n = 102	<i>P</i> -value
Medical treatment			
Aspirin	10 (90.9%)	89 (87.3%)	0.89
P2Y12 inhibitor	6 (54.5%)	70 (68.6%)	0.54
Heparin	3 (27.3%)	12 (11.8%)	0.33
VKA	1 (9.1%)	6 (5.9%)	0.81
NOAC	1 (9.1%)	7 (6.9%)	0.73

Table II. Medical treatment of radial artery and femoral artery pseudoaneurysm (psA) cohorts

VKA – vitamin K antagonists, NOAC – non-vitamin K oral anticoagulants.

**Table III.** Clinical manifestation and ultrasonographic characteristics of artery and femoral artery pseudoaneurysms (psA)

Parameter	Radial artery psA n = 11	Femoral artery psA n = 102	<i>P</i> -value
Clinical manifestation:			
Pain	9 (81.8%)	78 (76.5%)	0.98
Pulsation	8 (72.7%)	27 (26.5%)	< 0.01*
Bruise	6 (54.5%)	56 (54.9%)	0.77
Hematoma	6 (54.5%)	56 (54.9%)	0.77
PsA characteristics:			
PsA volume	1.2 ±1.2	3.4 (4.2)	0.04*
Number of psA sacs	2 (1–3)	1 (1-1)	< 0.01*
PsA neck length	2.1 ±2.1	7.3 ±7.6	0.04*

Table IV. Methods of treatment of radial artery and femoral artery pseudoaneurysms (psA)

Parameter	Radial artery psA n = 11	Femoral artery psA n = 102	<i>P</i> -value
Treatment method:			0.71
UGTI	10 (90.9%)	96 (94.1%)	
Compression	0 (0%)	1 (1.0%)	
Surgery	0 (0%)	2 (2.0%)	
Spontaneous embolization	1 (9.1%)	3 (2.9%)	
Time from cannulation to UGTI [h]	89 (15–126)	66 (25–118)	0.56

UGTI – ultrasound-guided thrombin injection.

countered in femoral psA. In addition, only in the FPA group were there cases where blood transfusion was administered (Table IV).

## Discussion

In the last years the percentage of the transradial approach in invasive procedures has overtaken the transfemoral access in our center, in accordance with current guidelines [6, 7]. The radial artery has become a preferable access for the majority of invasive cardiovascular procedures due to the fact that it reduces adverse clinical events, major bleeding as well as all-cause mortality [8, 9]. The MATRIX study revealed that the radial approach was associated with a significantly lower rate of surgical access site repair [8]. Moreover, RIVAL study investigators confirmed that radial artery puncture is correlated with 63% relative risk reduction of all major vascular complications and 70% relative risk reduction of pseudoaneurysm needing closure when compared to femoral artery access [9]. Our analysis revealed that the risk of iatrogenic pseudoaneurysm occurrence was over 4-fold higher in transfemoral procedures. Importantly, in the whole cohort only 2 patients with pseudoaneurysm were transferred directly for surgical treatment, which is contrary to numerous previous reports [3, 10–13]. In the past surgical procedures were the prevalent method of therapy of pseudoaneurysms, especially applied in large femoral psA when rapid expansion of the puncture site occurred and either concomitant distal ischemia or neurologic deficit due to local pressure was observed [12]. The precise engaging criteria for an operative procedure remain unknown. Nevertheless, psA diameter greater than 3 cm is a common indication for surgical management [13]. The most important finding in our study is that none of the patients qualified for conservative treatment crossed over to the operative arm. Non-surgical treatment was successful in all 111 consecutive patients. The prevalent method of pseudoaneurysm therapy in our center was UGTI, applied in 106 (93.8%) individuals. What is important, the percentage of the first thrombin injection success was as high as 90% in radial psA and 85% in femoral psA. Ultrasonographic assessment can reveal the predictors of pseudoaneurysm recurrence after UGTI such as the late to early velocity index [14].

In a few cases other methods such as compression or watchful waiting appeared to be sufficient. Based on previous studies and case reports, among non-surgical methods of pseudoaneurysm management one of the most popular is ultrasound guided compression therapy (USCT). It is a widely available, safe and effective technique that ensures psA repair at a satisfactory level of 74% [10] and 69% [11]. Failure of UGCT is attributed to factors such as puncture site artery, interventional procedure, size of aneurysm, neck diameter as well as use of anticoagulants [11]. Apart from UGTI also compres-

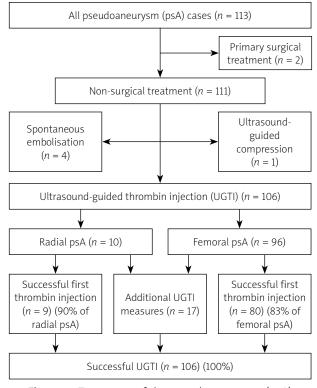

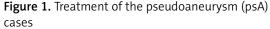

sive technique is applicable in radial psA as well with acceptable results that were confirmed by Burzotta *et al.* with a positive result in 10 out of 12 cases [15]. On the other hand there are some limitations of UGCT: it is time consuming and a very painful procedure for the patients. When comparing UGCT and UGTI effectiveness it seems that the latter has become the preferable method of treatment of iatrogenic pseudoaneurysms; the latest reports confirmed their efficacy as 94.8% and 98.9%, respectively [16, 17].

What is more, radial pseudoaneurysms have numerous disparities from femoral psA – they are smaller but usually more painful, with no asymptomatic cases, often encountered in women. There is no risk of serious bleeding complications in radial psA or risk of limb ischemia. During the radial psA UGTI the most preferable equipment is a linear US transducer with frequency of 7– 10 MHz along with a short-needle low-diameter syringe (e.g. 0.40 × 13 mm/27G × 1/2") for precise dosing of the thrombin.

Study limitations: Our study has several limitations. It is a single-center observational study. Despite the fact that the number of examined patients after a cardiovascular invasive procedure was high, our cohort of pseudoaneurysm cases is limited. What is more, some potentially important parameters might not have been included in the analysis. Finally, this is a single-center study; therefore, the results should be interpreted with caution.

# Conclusions

Ultrasound-guided thrombin injection (UGTI) is nowadays a very effective and safe method of iatrogenic pseudoaneurysm treatment. In high-volume centers the risk of an unsuccessful measure is negligibly low. Indispensable for the positive procedure outcome are adjusted equipment and optimal injection technique.

# Conflict of interest

The authors declare no conflict of interest.

## References

- 1. Kanei Y, Kwan T, Nakra NC, et al. Transradial cardiac catheterization: a review of access site complications. Catheter Cardiovasc Interv 2011; 78: 840-6.
- 2. Hadad MJ, Puvanesarajah V, Deune EG. Complications of transradial catheterization and cannulation. J Hand Surg Am 2019; 44: 973-9.
- 3. Stolt M, Braun-Dullaeus R, Herold J. Do not underestimate the femoral pseudoaneurysm. Vasa 2018; 47: 177-85.
- Stone PA, Campbell JE, AbuRahma AF. Femoral pseudoaneurysms after percutaneous access. J Vasc Surg 2014; 60: 1359-66.
- Ahmad F, Turner SA, Torrie A, Gibson M. latrogenic femoral artery pseudoaneurysms – a review of current methods of diagnosis and treatment. Clin Radiol 2008; 63: 1310-6.
- Collet JP, Thiele H, Barbato E, et al. 2020 ESC Guidelines for the management of acute coronary syndromes in patients presenting without persistent ST-segment elevation. Eur Heart J 2021; 42: 1289-367.
- 7. Knuuti J, Wijns W, Saraste A, et al. 2019 ESC Guidelines for the diagnosis and management of chronic coronary syndromes: The Task Force for the diagnosis and management of chronic coronary syndromes of the European Society of Cardiology (ESC). Eur Heart J 2019; 41: 407-77.
- 8. Valgimigli M, Gagnor A, Calabró P, et al. Radial versus femoral access in patients with acute coronary syndromes undergoing invasive management: a randomised multicentre trial. Lancet 2015; 385: 2465-76.
- 9. Jolly SS, Yusuf S, Cairns J, et al. Radial versus femoral access for coronary angiography and intervention in patients with acute coronary syndromes (RIVAL): a randomised, parallel group, multicentre trial. Lancet 2011; 377: 1409-20.
- 10. Popovic B, Freysz L, Chometon F, et al. Femoral pseudoaneurysms and current cardiac catheterization: evaluation of risk factors and treatment. Int J Cardiol 2010; 141: 75-80.
- 11. Shatnawi NJ, Al-Zoubi NA, Jarrah J, et al. Risk factors attributed to failure of ultrasound-guided compression for post-cardiac catheterization femoral artery pseudoaneurysms. SAGE Open Med 2019; 7: 2050312119843705.
- 12. Tosti R, Özkan S, Schainfeld RM, Eberlin KR. Radial artery pseudoaneurysm. J Hand Surg Am 2017; 42: 295.
- 13. Ates M, Sahin S, Konuralp C, et al. Evaluation of risk factors associated with femoral pseudoaneurysms after cardiac catheterization. J Vasc Surg 2006; 43: 520-4.
- 14. Kurzawski J, Janion-Sadowska A, Zandecki Ł, et al. Late to early velocity index as a predictor of iatrogenic femoral artery pseudoaneurysm recurrence in patients treated with ultrasound-guided thrombin injection. Arch Med Sci 2019; 17: 652-61.

- 15. Burzotta F, Mariani L, Trani C, et al. Management and timing of access-site vascular complications occurring after trans-radial percutaneous coronary procedures. Int J Cardiol 2013; 167: 1973-8.
- 16. Jargiełło T, Sobstyl J, Światłowski Ł, et al. Ultrasound-guided thrombin injection in the management of pseudoaneurysm after percutaneous arterial access. J Ultrason 2018; 18: 85-9.
- 17. Delf J, Ramachandran S, Mustafa S, et al. Factors associated with pseudoaneurysm development and necessity for reintervention: a single centre study. Br J Radiol 2019; 92: 20180893.